# Off-pump correction of coronary fistula: the single suture technique approach

Correção de fístula coronariana sem circulação extracorpórea: técnica da sutura única

Marco Antonio Vieira GUEDES<sup>1</sup>, Arlindo de Almeida RISO<sup>2</sup>, Miguel Barbero MARCIAL<sup>3</sup>, Noedir Antonio Groppo STOLF<sup>4</sup>

RBCCV 44205-1136

Abstract

The single suture technique was developed to obtain stabilization and exposure of all coronary branches during off-pump coronary artery bypass, while maintaining hemodynamic stability during the procedure. We describe the use of this technique during an off-pump correction of a coronary artery fistula associated with right coronary dilatation. The suggested technique is quicker and less complex than on-pump surgery. Furthermore, it can be a useful tool for congenital fistula correction in select cases, stimulating the practice of less invasive heart surgery in these patients.

Descriptors: Cardiopulmonary Bypass. Arteriovenous Fistula. Coronary Artery Disease. Congenital Abnormalities. Heart Defects, Congenital.

### Resumo

A técnica da sutura única foi desenvolvida para obter estabilização e exposição de todos os ramos coronarianos durante a cirurgia de revascularização do miocárdio, mantendo a estabilidade hemodinâmica durante o procedimento. Nós descrevemos a utilização desta técnica durante a correção de uma fístula arterial coronariana associada à dilatação coronariana direita, sem a utilização da circulação extracorpórea. A técnica sugerida é mais rápida e menos complexa do que a utilização do desvio cardiopulmonar. Além disso, essa técnica pode ser uma ferramenta útil para a correção de fístulas arteriais coronarianas em casos selecionados, permitindo a prática de abordagens menos invasivas nesses pacientes.

Descritores: Doença das Coronárias. Fístula Arteriovenosa. Circulação Extracorpórea. Cardiopatias Congênitas. Anormalidades Congênitas.

Work performed at Instituto do Coração do Hospital das Clínicas da Faculdade de Medicina da Universidade de São Paulo.

Correspondence address:

Marco Antonio Vieira Guedes

Cardiopatias Cirúrgicas Valvares. Av. Dr. Enéas de Carvalho Aguiar, 44 - São Paulo, SP, Brazil - CEP: 05403-000.

E-mail: guedesmarco@hotmail.com

<sup>1.</sup> PhD INCOR-HCFMUSP; Cardiovascular Surgeon.

Cardiovascular Surgeon; Assistant MD Surgical Congenital Cardiopathies Dept.- INCOR-HCFMUSP.

Lecturer; Associate Professor Surgical Congenital Cardiopathies Dept.- INCOR-HCFMUSP.

Lecturer; Head Professor Surgical Congenital Cardiopathies Dept.-INCOR-HCFMUSP.

# INTRODUCTION

The coronary artificial fistulas are rare abnormalities of the coronary arteries, either congenital or acquired, in which occur a mixture of the venous and arterial blood inside the cardiac chamber, great vessel or other structure, thus, not going through the myocardial capillary circulation. Although they are rare pathologic conditions, occurring between 0.3% and 0.8% in angiographic series, they are the main congenital anomaly of the coronary arteries that alter the hemodynamic cardiac parameters. Dilation of the coronary artery is frequent, although the degree of dilation not always correlates with the shunt size [1,2].

The operation is indicated when clinical symptoms occur, such as cardiac insufficiency and myocardial ischemia, or the presence of a high flux fistula in an asymptomatic patient. Usually, the surgical correction is performed with the aid of cardiopulmonary bypass (CBP), however, the approach without ECC can be useful in selected cases [3].

The authors describe the surgical correction of a coronary arterial fistula without using extracorporeal circulation, by means of an alternative technique, using a single suture for the exposition of the branches of the right coronary artery.

# **CASE REPORT**

Child, 11 months-old, male, weighting 9.5 kg, presented symptoms of cardiac insufficiency functional class III of *The New York Heart Association*. The transthoracic echocardiogram evidenced a significant increase of the right coronary artery (6.5 mm) associated to the arterial fistula between the right coronary artery and the right ventricle, next to ring of the tricuspid valva. The cardiac catheterism confirmed the echocardiographic findings and also added the presence of aorta "stolen flow". According the nomenclature proposed by *The International Congenital Heart Surgery Nomenclature and Database Project of The Society of Thoracic Surgeons (STS) and The European Association for Cardio-thoracic Surgery (EACTS)*, that patient holds a type A fistula between the right coronary artery and the right ventricle [4].

# Surgical technique

Following general anesthesia, the transesophagic echocardiogram transducer was placed as usual. After the sternotomy and the opening of the pericardial bag, it was identified an increase in diameter of the right coronary artery and the presence of an arterial fistula. The fistulous tract was identified by the fremitus situated on the cardiac diaphragmatic wall.

The heart was mobilized and a single suture of Mercilene® 2.0 wire was performed on the oblique sinus of

the pericardium, in an equidistant position between the inferior vena cava and the left inferior pulmonary vein and, afterwards, trespassed by double cardiac tape.

The operation table was moved to the Trendelemburg position and the two arms of the cardiac tape were tractioned downwards and sidewise, each arm on each side, as shown in Figure 1.

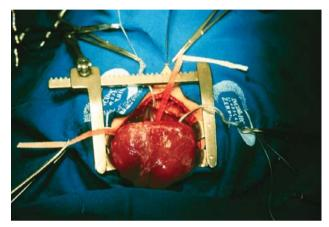

Fig. 1 - Exposure of the heart diaphragmatic wall by means of the single suture technique

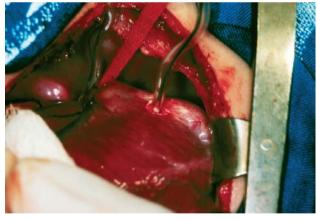

Fig. 2 - Interruption of flow of the fistulous tract with a tourniquet

A tourniquet was used in order to interrupt the flow through the coronary fistula after passing a stitch in "U", using a Mercilene® 2.0 wire with pledgets around the fistula (Figure 2). Therefore, the behavior of the hemodynamic and do flow of the fistula were evaluated by the transesophagic echocardiography, being performed, afterwards, the definitive closure the tourniquet's own wire. A specific approach for the dilation of the coronary artery was not performed.

During the operation no hemodynamic instability was observed. The patient left the ICU and the hospital on the 1st and 7th postoperative day, respectively, after clinical

optimization and the performance of control transthoracic echocardiogram confirming the coronary fistula closure.

## DISCUSSION

The congenital fistulous connections, between the coronary system and the cardiac chambers, are rare conditions that apparently represent the persistence of the embryonic and sinusoid intertrabecular spaces [1].

The occlusion of the fistulous tract can be performed by the intracavitary approach ligating the endocardic fistula, or by extracavitary approach, ligating the epicardic fistula, with optional usage of extracorporeal circulation. In a review article of 27 years of experience, Kamiya et al. [3] showed that only 20% of the cases were operated without ECC. In Brazil, Groppo et al. [5] published a report of three cases operated successfully, being only one of the pediatric group e without the usage of ECC. The usage of percutaneous treatment is an option in selected cases, presenting results similar to the surgical procedure.

The single suture technique has been largely used in the myocardial revascularization surgery with ECC. This technique was developed in order to obtain hemodynamic stability in the exposure of the coronary arterial branches during the surgery without ECC, especially the branches of the anterior and cardiac diaphragmatic wall [6]. This characteristic is vital in the correction of coronary arterial fistulas, for most of the fistulas injure the right coronary artery or the anterior interventricular artery. The circumflex branch is rarely severed. Furthermore, the fistulas are generally single and local connections [1].

The authors believe that three points are essential for the success of the operation:

- 1. The usage of different positions and degrees of traction of the arms of the cardiac tape in order to facilitate the exposure of the target coronary arteries, reducing the manipulation of the heart and the great vessels;
- 2. The usage of different positions of the operation table in order to obtain a better exposure of the heart;

3. The usage of a tourniquet followed by hemodynamic evaluation and echocardiographic confirmation of flow interruption through the fistulous tract, prior to the definitive procedure.

Therefore, the suggested technique is fast and less complex when compared to the surgery using ECC. It reduces the operation time, simplifies the procedure and can be a useful tool in the surgical correction of coronary fistulas. In addition, the described technique can motivate the practice of less invasive cardiac surgeries in these cases.

## REFERENCES

- Gowda RM, Vasavada BC, Khan IA. Coronary artery fistulas: clinical and therapeutic considerations. Int J Cardiol. 2006;107(1):7-10.
- 2. Hauser M. Congenital anomalies of the coronary arteries. Heart. 2005;91(9):1240-5.
- 3. Kamiya H, Yasuda T, Nagamine H, Sakakibara N, Nishida S, Kawasuji M, et al. Surgical treatment of congenital coronary artery fistulas: 27 years' experience and a review of the literature. J Card Surg. 2002;17(2):173-7.
- Dodge-Khatami A, Mavroudis C, Backer CL. Congenital Heart Surgery Nomeclature and Database Project: anomalies of the coronary arteries. Ann Thorac Surg. 2000;69(4 Suppl):S270-97.
- Groppo AA, Coimbra LF, Santos MVN. Fístula da artéria coronária: relato de três casos operados e revisão da literatura. Rev Bras Cir Cardiovasc. 2002;17(3):271-5.
- D'Ancona G, Karamanoukian H, Lima R, Ricci M, Bergsland J, Rossman J, et al. Hemodynamic effects of elevation and stabilization of the heart during off-pump coronary surgery. J Card Surg. 2000;15(6):385-91.