

Vena Cava Filter Misplacement: A Killer Traveler

Leonardo Rufino Garcia¹, MD; André Monti Garzesi¹, MD; Antonio Sérgio Martins¹, MD, PhD; Marccone Lima Sobreira¹, MD, PhD; Flavio de Souza Brito¹, MD, PhD; Marcello Laneza Felicio¹, MD, PhD



DOI: 10.21470/1678-9741-2021-0438

ABSTRACT

Inferior vena cava filter embolization is not uncommon and can reach 11.8%. However, device migration to the heart is not frequent and occurs in cases after inferior vena cava filter fracture. We present the case of a young woman who was submitted to a routine inferior vena cava filter placement three days before and presented with hemodynamic

instability. Since the device was not retrievable, the surgical team opted for an open cardiac surgery under cardiopulmonary bypass to remove the inferior vena cava filter and avoid other further complications.

Keywords: Cardiopulmonary Bypass. Thoracic Surgery. Equipment and Supplies. Hemodynamics. Vena Cava Filters.

Abbreviations, Acronyms & Symbols

IVCF	= Inferior vena cava filter
VTE	= Venous thromboembolism

INTRODUCTION

In this educational forum, we present the case of a 47-year-old female patient in clinical follow-up because of abnormal uterine bleeding due to uterine myomatosis. Three days after a routine inferior vena cava filter (IVCF) implantation for previous deep vein thrombosis, she presented with tachycardia, hypotension, and hemodynamic instability. The hypothesis of pulmonary thromboembolism was then made. After chest tomography, the medical team verified that the device had migrated to the right atrium (Figure 1), with a punctual perforation diagnosed after pericardiectomy (Figure 2).

QUESTIONS

- What are the IVCF placement indications?
- What are the possible IVCF complications?
- Which are the IVCF types, and when retrieval is indicated?
- How was the surgical treatment?

Discussion of Questions

Question A. Venous thromboembolism (VTE) is the third most common cause of cardiovascular disease, following myocardial infarction and stroke^[1]. When it occurs in the lungs as pulmonary thromboembolism, it is associated with a high risk of poor outcomes^[2]. The first-line therapy for these serious conditions is anticoagulation with heparin products, vitamin K antagonists, and novel oral anticoagulation agents such as apixaban, dabigatran, edoxaban, and rivaroxaban^[3].

¹Department of Surgery, Universidade Estadual Paulista (UNESP), Botucatu, São Paulo, Brazil.

This study was carried out at the Department of Surgery, Universidade Estadual Paulista (UNESP), Botucatu, São Paulo, Brazil.

Correspondence Address:

Leonardo Rufino Garcia

<https://orcid.org/0000-0002-8280-471X>

Department of Surgery, Universidade Estadual Paulista (UNESP)

Av. Prof. Mário Rubens Guimarães Montenegro, s/n, Botucatu, SP, Brazil

Zip Code: 18618-687

E-mail: lrufinogarcia@gmail.com; rufino.garcia@unesp.br

The absolute indication for IVCF placement is in patients with VTE and contraindication to anticoagulation due to a major risk of bleeding or in patients who have failed this treatment^[1,2]. Some expanded indications vary according to medical societal guidelines. They include previous anticoagulated patients with recurrent VTE, deep vein thrombosis progression, free-floating proximal or ilio caval deep vein thrombosis, and increased risk of death from secondary embolization^[4].

Question B. In general, IVCF placement is considered safe, and the mortality rate of this procedure is 0.12%^[5]. Nevertheless, perioperative and delayed complications might occur (between 5% and 23%)^[6] and are more frequent 30 days after placement of not retrieved devices^[1]. Perioperative complications include access site bleeding, thrombosis, infection, arteriovenous fistula, filter tilt, and incomplete opening. Delayed complications include filter migration, fracture, thrombosis, pulmonary embolism, vessel and organ perforation, and embolization^[2].

Question C. There are two general types of IVCF. Non-retrievable or permanent — available since the late 1960s and used for patients with long-term contraindication to anticoagulation — and retrievable or temporary — which can be removed after conditions associated with the implant resolves^[1]. According to a Food and Drug Administration (or FDA) statement in 2010, filter removal is recommended as soon as protection from pulmonary thromboembolism is no longer needed^[2]. Another indication of filter removal is when there are symptoms from migration or perforation. When IVCF components are outside the vascular system, open surgical procedures take place instead of an endovascular approach^[2].

Question D. After the clear diagnostic of IVCF embolization to the right atrium (Figure 1), the patient underwent cardiac surgery on an emergency basis. Medium sternotomy, bicaval cannulation, and cardiopulmonary bypass for device resection via right atriotomy were performed. The procedure was carried out in a beating heart fashion with a cardiopulmonary bypass time of 30 minutes. Large clots and the filter were removed (Figure 3A/Video 1). The patient was then weaned off extracorporeal circulation and is currently in postoperative recovery. In Figure 3B we can see IVCF with some clots after removal.

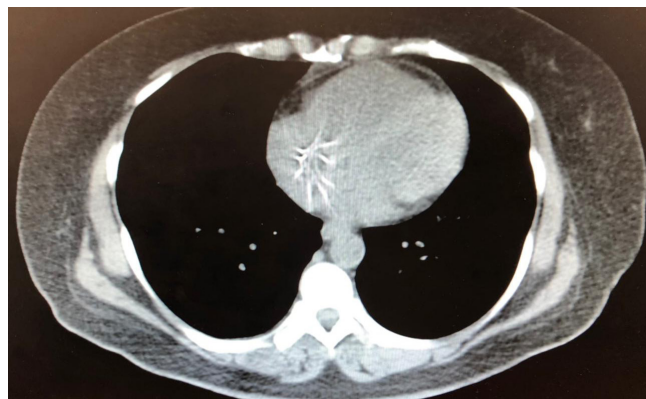

Fig. 1 - Chest tomography with inferior vena cava filter inside the right atrium.

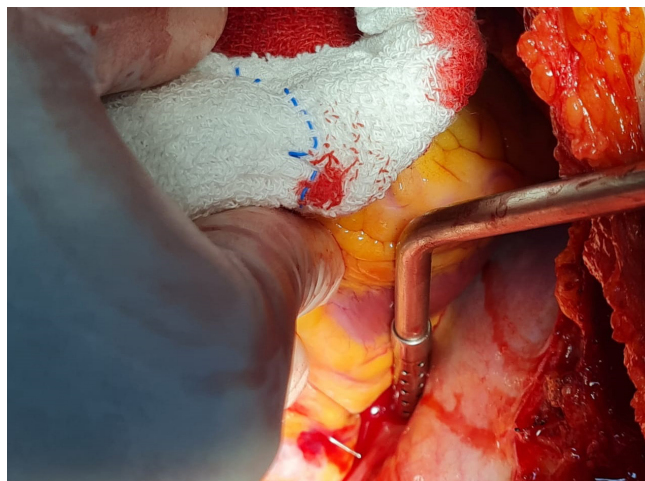

Fig. 2 - Right atrium perforated by inferior vena cava filter.

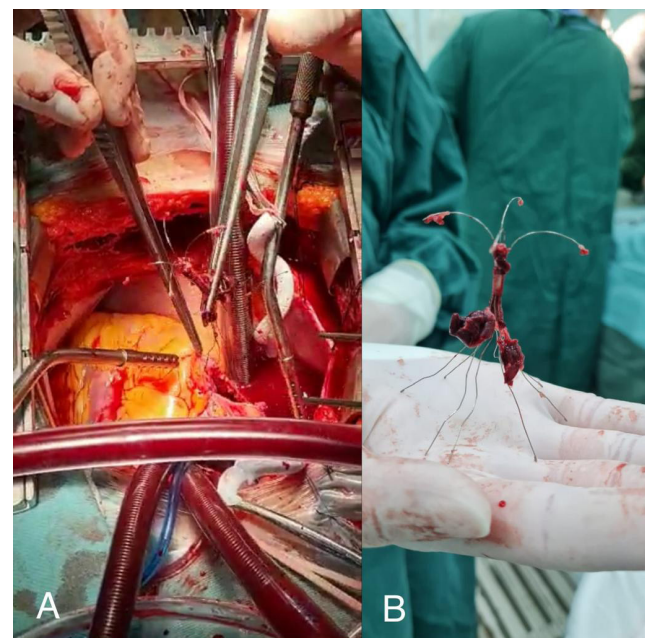

Fig. 3 - A) Inferior vena cava filter (IVCF) removal after right atriotomy; B) IVCF with clots after removal.



Video 1 - Inferior vena cava filter being removed after cardiopulmonary bypass start via right atriotomy.

BRIEF CONSIDERATIONS OF THE CASE REPORTED

Filter migration is defined as > 2 cm displacement of the device from its original position, and its rate of occurrence is between 0 and 11.8%^[2]. Minimal migration may remain asymptomatic. Nevertheless, when it involves the heart, the risk of a potentially fatal complication increases as we can see in the case description. Cardiac surgery teams should be involved in the treatment process since cardiopulmonary bypass techniques are part of their armamentarium.

Filter perforation occurs when there is > 3 mm penetration outside of the vena cava wall. The rate of this complication may vary between 0 and 12.4%. IVCF penetration of adjacent structures can cause important morbidity and mortality. Retroperitoneal and gastrointestinal bleeding, aortic and duodenal penetration, ureter invasion, and cardiac tamponade may happen^[2].

LEARNING POINTS

- Patients with VTE and absolute contraindication to anticoagulation may benefit from IVCF placement^[1,7].
- These devices can be permanent or retrievable and complications associated with their placement are well known and more common with not retrieved devices^[8].
- In conclusion, assistant physicians and cardiovascular surgeons must keep in mind this potentially fatal complication, particularly when IVCF retrieval is not feasible.

No financial support.

No conflict of interest.

Authors' Roles & Responsibilities

LRG	Substantial contributions to the conception or design of the work; or the acquisition, analysis, or interpretation of data for the work; drafting the work or revising it critically for important intellectual content; agreement to be accountable for all aspects of the work in ensuring that questions related to the accuracy or integrity of any part of the work are appropriately investigated and resolved; final approval of the version to be published
AMG	Substantial contributions to the conception or design of the work; or the acquisition, analysis, or interpretation of data for the work; drafting the work or revising it critically for important intellectual content; agreement to be accountable for all aspects of the work in ensuring that questions related to the accuracy or integrity of any part of the work are appropriately investigated and resolved; final approval of the version to be published
ASM	Substantial contributions to the conception or design of the work; or the acquisition, analysis, or interpretation of data for the work; drafting the work or revising it critically for important intellectual content; agreement to be accountable for all aspects of the work in ensuring that questions related to the accuracy or integrity of any part of the work are appropriately investigated and resolved; final approval of the version to be published

MLS **Substantial contributions to the conception or design of the work; or the acquisition, analysis, or interpretation of data for the work; drafting the work or revising it critically for important intellectual content; agreement to be accountable for all aspects of the work in ensuring that questions related to the accuracy or integrity of any part of the work are appropriately investigated and resolved; final approval of the version to be published**

FSB **Substantial contributions to the conception or design of the work; or the acquisition, analysis, or interpretation of data for the work; drafting the work or revising it critically for important intellectual content; agreement to be accountable for all aspects of the work in ensuring that questions related to the accuracy or integrity of any part of the work are appropriately investigated and resolved; final approval of the version to be published**

MLF **Substantial contributions to the conception or design of the work; or the acquisition, analysis, or interpretation of data for the work; drafting the work or revising it critically for important intellectual content; agreement to be accountable for all aspects of the work in ensuring that questions related to the accuracy or integrity of any part of the work are appropriately investigated and resolved; final approval of the version to be published**

REFERENCES

1. Marron RM, Rali P, Hountras P, Bull TM. Inferior vena cava filters: past, present, and future. *Chest*. 2020;158(6):2579-89. doi:10.1016/j.chest.2020.08.002.
2. Li X, Haddadin I, McLennan G, Farivar B, Staub D, Beck A, et al. Inferior vena cava filter - comprehensive overview of current indications, techniques, complications and retrieval rates. *Vasa*. 2020;49(6):449-62. doi:10.1024/0301-1526/a000887.
3. Madan S, Shah S, Dale P, Partovi S, Parikh SA. Use of novel oral anticoagulant agents in venous thromboembolism. *Cardiovasc Diagn Ther*. 2016;6(6):570-81. doi:10.21037/cdt.2016.11.17.
4. Kearon C, Akl EA, Ornelas J, Blaivas A, Jimenez D, Bounameaux H, et al. Antithrombotic therapy for VTE disease: CHEST guideline and expert panel report. *Chest*. 2016;149(2):315-52. Erratum in: *Chest*. 2016;150(4):988. doi:10.1016/j.chest.2015.11.026.
5. Kinney TB. Update on inferior vena cava filters. *J Vasc Interv Radiol*. 2003;14(4):425-40. doi:10.1097/01.rvi.0000064860.87207.77.
6. Caplin DM, Nikolic B, Kalva SP, Ganguli S, Saad WE, Zuckerman DA, et al. Quality improvement guidelines for the performance of inferior vena cava filter placement for the prevention of pulmonary embolism. *J Vasc Interv Radiol*. 2011;22(11):1499-506. doi:10.1016/j.jvir.2011.07.012.
7. Holly BP, Funaki B, Lessne ML. Inferior vena cava filters: why, who, and for how long? *Clin Chest Med*. 2018;39(3):645-50. doi:10.1016/j.ccm.2018.04.015.
8. Girard P, Meyer G. The vena cava filter mystery and misery. *Thromb Res*. 2017;153:129-31. doi:10.1016/j.thromres.2017.03.004.



This is an open-access article distributed under the terms of the Creative Commons Attribution License.