COVID-19 Positive Cohort Undergoing Cardiac Surgery: A Possible Un(3H)oly Trinity of Hypoxia-Hemolysis-Hyperinflammation

Rohan Magoon¹, DM, MD; Ramesh Kashav¹, MD; Jes Jose², MD; Ashish Walian¹, MD, PDCC; Souvik Dey¹, MD

DOI: 10.21470/1678-9741-2021-0077

ABSTRACT

While the fraternity continues to ponder on the mechanisms by which coronavirus disease (COVID-19) positivity affects the outcome of cardiac surgical subset, we put forth a 3H (Hypoxia-Hemolysis-Hyperinflammation) trilogy aimed at elucidating the liaison between cardiopulmonary bypass (commonly employed for cardiac surgical

Abbreviations, acronyms & symbols	
ARDS	= Acute respiratory distress syndrome
СРВ	= Cardiopulmonary bypass
COVID-19	= Coronavirus disease
DIC	= Disseminated intravascular coagulation
HIF	= Hypoxia-inducible factor
IL-6	= Interleukin-6
LDH	= Lactate dehydrogenase
PPE	= Personal protective equipment
NFκB	= Nuclear factor kappa B
SARS-CoV-2	= Severe acute respiratory syndrome coronavirus 2
TNF-α	= Tumour necrosis factor alpha

INTRODUCTION

Amidst reports of poor perioperative outcomes in cardiac surgical patients ailing from severe acute respiratory syndrome coronavirus 2 (SARS-CoV-2) pneumonia^[1-3], we feel motivated to put forth a 3H (Hypoxia-Hemolysis-Hyperinflammation) trilogy explaining the possible perils of an interaction between cardiopulmonary bypass (CPB, commonly employed for cardiac surgical conduct) and coronavirus disease (COVID-19) infection.

conduct) and COVID-19 infection. A sound comprehension of the same can doubtlessly assist the perioperative team in staging a well-directed pathophysiology-driven management approach. Keywords: Covid-19. SARS-CoV-2. Cardiopulmonary Bypass. Hemolysis. Comprehension. Hypoxia.

While the 3Hs constitute an old challenge for perioperative cardiac practice, the pathophysiology related to COVID-19 provides new linking mechanisms to promote an enhanced crosstalk between the 3Hs. Needless to say, the aforementioned intensifies the pre-existing challenges with every likelihood of this trinity to be at the heart of the resultant organ dysfunction and subsequent morbidity and mortality in COVID-19 positive cardiac surgical cohort.

Figure 1 illustrates the common links of COVID-19 and CPB3H insult alongside the role of possible interconnections in accentuating the consequences of the underlying double hit trimodal insult.

CPB 3H COVID-19: A Double-Trouble Situation

I. Hypoxia at the tissue level

Given a prevailing hypoxemic milieu and an inadequate tissue oxygenation inthe setting of COVID-19-related acute respiratory distress syndrome (ARDS)^[4], cardiopulmonary bypass (CPB) associated microcirculatory alterations (in background of a non-pulsatile perfusion) are expected to be rather poorly tolerated at the tissue level despite an improved and controlled oxygenation on CPB^[5]. Moreover, CPB-related hemodilution makes the matter even worse. Whileprolonged aortic cross-

Correspondence Address: Souvik Dev

b https://orcid.org/0000-0001-8697-6423

Department of Cardiac Anaesthesia, Atal Bihari Vajpayee Institute of Medical Sciences (ABVIMS) and Dr. Ram Manohar Lohia Hospital, Baba Kharak Singh Marg, New Delhi, India - Zip code: 110001 E-mail: souvik_23march@yahoo.co.in

> Article received on January31st, 2021. Article accepted on July 21st, 2021.

¹Department of Cardiac Anaesthesia, Atal Bihari Vajpayee Institute of Medical Sciences (ABVIMS) and Dr. Ram Manohar Lohia Hospital, Baba Kharak Singh Marg, New Delhi, India.

²Department of Anaesthesia, Atal Bihari Vajpayee Institute of Medical Sciences (ABVIMS) and Dr. Ram Manohar Lohia Hospital, Baba Kharak Singh Marg, New Delhi, India.

This study was carried out at the Department of Cardiac Anaesthesia, Atal Bihari Vajpayee Institute of Medical Sciences (ABVIMS) and Dr. Ram Manohar Lohia Hospital, Baba Kharak Singh Marg, New Delhi, India.

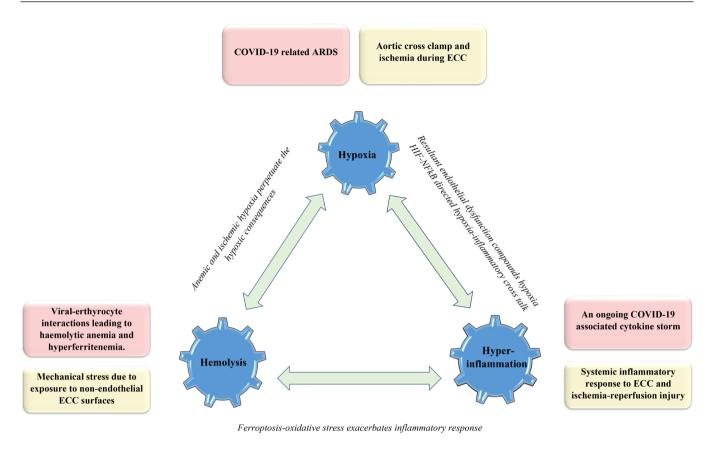

Fig. 1 - Illustration of the 3H (Hypoxia-Hemolysis-Hyperinflammation) trimodal insult owing to a double hit by COVID-19 (represented in pink) and CPB (represented in yellow). ARDS=acute respiratory distress syndrome; CPB=cardiopulmonary bypass; HIF=hypoxia-inducible factor; NFκB=nuclear factor-kappa B

clamp and CPB times translate into ischemic tissue burden, the concerns about circulatory arrest (mandatory for complex openheart surgeries) become manifold^[5,6].

II. Hemolysis

On one hand, mechanical shear stress and exposure to nonendothelial CPB surfaces predispose to hemolysis^[7]. On the other hand, plausible viral-erythrocytic interactions are equally conducive to an aggravated red blood corpuscular lysis^[7]. The present understanding of these interactions reveals that ACE2, CD26 and CD147 erythrocytic receptors serve as potential attachment sites for SARS-CoV-2 coupling, promoting hemolysis in turn by allowing the virus to mount an attack on the 1-beta haemoglobin chain. At the same time, the hepcidin-mimicking attribute of SARS-CoV-2 augments the level of circulating tissue ferritin alongside serum iron deficiency and anemia^[8].

III. Hyperinflammation

Stage III or the hyperinflammatory phase of COVID-19 infection is associated with a significant immuno-inflammatory response or cytokine storm with a marked elevation of inflammatory markers such as interleukin-6 (IL-6), C-reactive

protein (CRP), lactate dehydrogenase (LDH), tumour necrosis factor alpha (TNF-a), etc.^[9,10]. Focusing on the conduct of CPB in COVID-19 infected patients, the inexorable systemic inflammatory response to CPB^[10-12] and the concomitant ischemia-reperfusion injury can compound the ongoing SARS-CoV-2 cytokine storm with potentially detrimental outcomes^[13,14].

The 3H Liaison

While the anemic hypoxia owing to hemolysis understandably perpetuates the ongoing hypoxic consequences staging obvious interactions between the Hemolysis-Hypoxia facets of the 3H liaison, other intricate molecular mechanisms associate the Hypoxia-Hyperinflammation facets wherein hypoxia-inducible factor (HIF) is closely linked to the nuclear factor kappa B (NFkB) inflammatory pathway^[15]. In turn, the inflammatory endothelial dysfunction or endothelitis, particularly in the pulmonary microvasculature, accentuates hypoxemia^[16,17]. Despite a widespread endothelitis at the cornerstone of systemic thrombotic consequences, description of an overwhelming thrombosis in the lungs compared to the whole body in COVID-19 patients has paved the way for a neoteric proposition of coining this underlying phenomenon as a 'pulmonary intravascular coagulopathy' in contrast to the usual

nomenclature of disseminated intravascular coagulation (DIC) ^[18]. In addition to the thrombotic sequelae, the inflammatory contribution to pulmonary arterial hypertension also adds to the hypoxic predilection^[19]. With respect to the Hemolysis-Hyperinflammation crosstalk, the hyperferritenemia and the resultant ferroptosis lead to a considerable oxidative stress that can potentially exasperate the prevailing systemic inflammatory state (Figure 1)^[8].

General Surgical Concerns

Health care professionals currently face peculiar challenges in the operating room and intensive care unit. Establishment of a definitive airway, suctioning, noninvasive and positive pressure mask ventilation, and supraglottic airway devices are considered risk factors for high aerosol production during surgery and postoperative care^[20]. Moreover, establishment of a surgical airway (tracheostomy, cricothyrotomy) requires additional precautions and protective measures to avoid aerosolization, such as use of personal protective equipment (PPE) kit, advancement of endotracheal tube before puncturing the cricothyroid membrane, use of a cuffed tube, holding ventilation (if possible) when the trachea is open and compulsory use of a heat and moisture exchange filter^[21,22]. This is aggravated in the cardiac surgical set-up owing to a prolonged post-operative mechanical ventilation and frequent requirement of suctioning, increasing the risk of disease spread.

On the other hand, the application of positive endexpiratory pressure commonly employed in the treatment of COVID-19 patients can negatively interact in patients after heart surgery, impairing right ventricular output and accentuating left ventricular diastolic dysfunction^[23]. Similarly, an increased systemic inflammatory response, endothelial dysfunction and coagulopathy inexorably associated with cardiac surgical patient subset become even more relevant in COVID-19 patients (pre-existing hyperinflammation and hypercoagulopathy) aggravating the risk of end-organ dysfunction such as stroke and bleeding diathesis^[24,25].

Therefore, stratifying patients according to disease acuity, time permitted for preoperative testing for COVID-19, a judicial use of personal protective equipment kits and precautions to minimizing the exposure risk to the health care system has been advised by the American Heart Association and the American College of Surgeons amidst this fearsome pandemic era^[26].

CONCLUSION

In the context of the ongoing viral pandemic, it is imperative to reconsider a strengthened and well-aligned perioperative antiinflammatory armamentarium, rheological preservation on CPB closely backed by sophisticated tissue oxygenation monitoring, improved organ perfusion and ultrafiltration strategies on CPB, and the incorporation of advancements in CPB such as biocompatible circuits with miniaturized designs, in order to mount a concerted endeavour to combat the unholy trinity of Hypoxia-Hemolysis-Hyperinflammation in our high-risk cardiac surgical patients suffering from COVID-19. The importance of the aforementioned discussion is heralded in the title of an Editorial by Seelhammer etal.^[27] in a leading cardiothoracic and vascular anesthesia journal where they even consider a life-saving modality of extracorporeal membrane oxygenation (ECMO) in COVID-19 as anunhappy marriage of endothelial dysfunction and hemostatic derangements.

No financial support. No conflict of interest.

Authors' Roles & Responsibilities

- RM Substantial contributions to the conception or design of the work; or the acquisition, analysis or interpretation of data for the work; drafting the work or revising it critically for important intellectual content; final approval of the version to be published
- RK Drafting the work or revising it critically for important intellectual content; final approval of the version to be published
- JJ Substantial contributions to the conception or design of the work; or the acquisition, analysis or interpretation of data for the work; final approval of the version to be published
- AW Drafting the work or revising it critically for important intellectual content; final approval of the version to be published
- SD Substantial contributions to the conception or design of the work; or the acquisition, analysis or interpretation of data for the work; drafting the work or revising it critically for important intellectual content; final approval of the version to be published

REFERENCES

- 1. Katsiampoura A, Perozo C, Varkaris A, Vellayappan S, Tam MZ, Vellayappan U, et al. Covid-19 positivity affects outcome of cardiac surgical patients. J Card Surg. 2020;35(12):3650-2. doi:10.1111/jocs.14982.
- 2. Damodaran S, Joshi SS, Kumar V S, Natarajan P, Patangi SO, Kumaran T. COVID convalescence-A boon or bane in cardiac surgery?: a "second hit" hypothesis. J Cardiothorac Vasc Anesth. 2021;35(11):3315-8.
- 3. Magoon R, ItiShri, Kaur Kohli J, Kashav R. Postoperative inflammation to "hyper"-inflammation: cryptic COVID-19 connections! Paediatr Anaesth. 2021;31(3):380-1. doi:10.1111/pan.14121.
- 4. Magoon R. COVID-19 and congenital heart disease: cardiopulmonary interactions for the worse! Paediatr Anaesth. 2020t;30(10):1160-1. doi:10.1111/pan.14004.
- Biedrzycka A, Kowalik M, Pawlaczyk R, Jagielak D, Świetlik D, Szymanowicz W, et al. Aortic cross-clamping phase of cardiopulmonary bypass is related to decreased microvascular reactivity after short-term ischaemia of the thenar muscle both under intravenous and volatile anaesthesia: a randomized trial. Interact Cardiovasc Thorac Surg. 2016;23(5):770-8. doi:10.1093/icvts/ivw232.
- 6. Magoon R, Kaushal B, Jose J, Kashav R. Predicting lactate elevation in neonatal cardiac surgery: can the sugars be overlooked? J Cardiothorac Vasc Anesth. 2021;35(7):2243-4. doi:10.1053/j.jvca.2020.11.028.
- 7. Magoon R, Dey S, Walian A, Kashav R. Nitric oxide: renoprotective

in cardiac surgery! Braz J Cardiovasc Surg. 2020;35(4):602-3. doi:10.21470/1678-9741-2020-0080.

- 8. Cavezzi A, Troiani E, Corrao S. COVID-19: hemoglobin, iron, and hypoxia beyond inflammation. A narrative review. Clin Pract. 2020;10(2):1271. doi:10.4081/cp.2020.1271.
- Siddiqi HK, Mehra MR. COVID-19 illness in native and immunosuppressed states: a clinical-therapeutic staging proposal. J Heart Lung Transplant. 2020;39(5):405-7. doi:10.1016/j.healun.2020.03.012.
- 10. Magoon R, Jain A. Haematological inflammatory prognostication in COVID-19: points to ponder! Am J Emerg Med. 2021;45:565-6. doi:10.1016/j.ajem.2020.12.070.
- 11. Magoon R, Loona M, Kohli JK, Kashav R. Cytokine adsorption in cardiac surgery: where do we stand? Braz J Cardiovasc Surg. 2020;35(3):XV-XVI. doi:10.21470/1678-9741-2019-0480.
- Magoon R, Makhija N, Das D. Vasoplegic syndrome after cardiac surgery: better the devil you know! J Card Surg. 2019;34(12):1679-80. doi:10.1111/ jocs.14297.
- Dey S, Kashav R, Kohli JK, Magoon R, ItiShri, Walian A, et al. Systemic immune-inflammation index predicts poor outcome after elective off-pump CABG: a retrospective, single-center study. J Cardiothorac Vasc Anesth. 2021;35(8):2397-404. doi:10.1053/j.jvca.2020.09.092.
- 14. Magoon R, Makhija N. Endothelial glycocalyx and cardiac surgery: newer insights. J Cardiothorac Vasc Anesth. 2020;34(1):310-1. doi:10.1053/j. jvca.2019.07.003.
- 15. Biddlestone J, Bandarra D, Rocha S. The role of hypoxia in inflammatory disease (review). Int J Mol Med. 2015;35(4):859-69. doi:10.3892/ ijmm.2015.2079.
- 16. Magoon R, ItiShri, Kohli JK, Kashav R. Inhaled milrinone for sick COVID-19 cohort: a pathophysiology driven hypothesis! Med Hypotheses. 2021;146:110441. doi:10.1016/j.mehy.2020.110441.
- 17. Magoon R. Pulmonary vasculature in COVID-19: mechanism to monitoring! Korean J Anesthesiol. 2021;74(2):186-7. doi:10.4097/kja.20536.

- Belen-Apak FB, Sarialioğlu F. Pulmonary intravascular coagulation in COVID-19: possible pathogenesis and recommendations on anticoagulant/thrombolytic therapy. J Thromb Thrombolysis. 2020;50(2):278-80. doi:10.1007/s11239-020-02129-0.
- 19. Magoon R. The pulmonary circuit dynamics in COVID-19! J Anesth. 2021;35(1):161. doi:10.1007/s00540-020-02869-6.
- 20. Di Saverio S, Pata F, Khan M, letto G, Zani E, Carcano G. Convert to open: the new paradigm for surgery during COVID-19? Br J Surg. 2020;107(7):e194.
- 21. Lima DS, Ribeiro Junior MF, Vieira-Jr HM, Campos T, Saverio SD. Alternatives for establishing a surgical airway during the COVID-19 pandemic. Rev Col Bras Cir. 2020;47:e20202549. doi:10.1590/0100-6991e-20202549.
- 22. Yánez Benítez C, Güemes A, Aranda J, Ribeiro M, Ottolino P, Di Saverio S, et al. Impact of personal protective equipment on surgical performance during the COVID-19 pandemic. World J Surg. 2020;44(9):2842-7. doi:10.1007/s00268-020-05648-2.
- 23. Magoon R. Left-ventricular diastolic dysfunction in coronavirus disease: opening Pandora's box! Korean J Anesthesiol. 2021;74(6):557-8. doi:10.4097/kja.21010.
- 24. Magoon R, Bansal N, Singh A, Kashav R. Methylene blue: subduing the post COVID-19 blues! Med Hypotheses. 2021;150:110574.
- 25. Magoon R. COVID-19 related strokes: Pandora's Box may open as the p(c) lot thickens! Neurologia. 2021;36(7):562-3. doi:10.1016/j.nrl.2021.03.004.
- 26. Patel V, Jimenez E, Cornwell L, Tran T, Paniagua D, Denktas AE, et al. Cardiac surgery during the coronavirus disease 2019 pandemic: perioperative considerations and triage recommendations. J Am Heart Assoc. 2020;9(13):e017042. doi:10.1161/JAHA.120.017042.
- 27. Seelhammer TG, Plack D, Lal A, Nabzdyk CGS. COVID-19 and ECMO: an unhappy marriage of endothelial dysfunction and hemostatic derangements. J Cardiothorac Vasc Anesth. 2020;34(12):3193-6.



This is an open-access article distributed under the terms of the Creative Commons Attribution License.